

CASE REPORT: IMPLANT OF K-MOD FEMUR AND K-MOD REV TIBIA ON A 82-YEARS-OLD WOMAN SUFFERING FROM GONARTHROSIS WITH SEVERE SINKING OF THE MEDIAL PLATE

Surgeon: Dr. Pietro CAVALIERE

Hospital: Istituto Ortopedico "Franco Scalabrino"
Messina (Italy)

Surgery date: 17th January 2022

Patient : 82-years-old woman, suffering from
gonarthrosis with severe sinking of the medial
plate, causing a deviation in varus



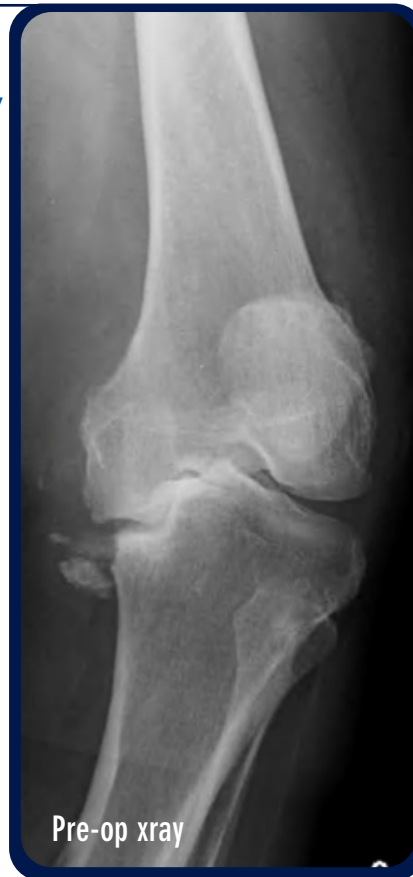

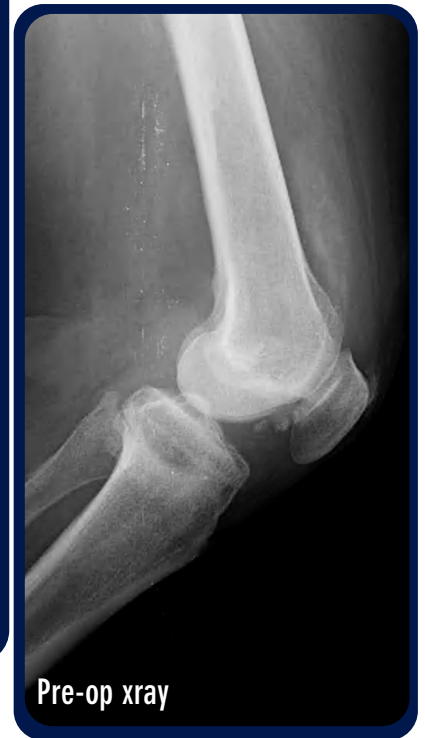

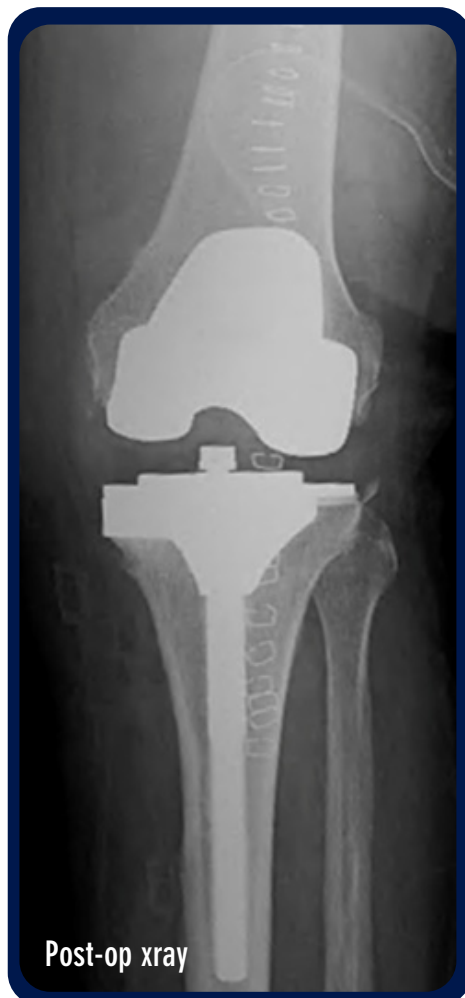

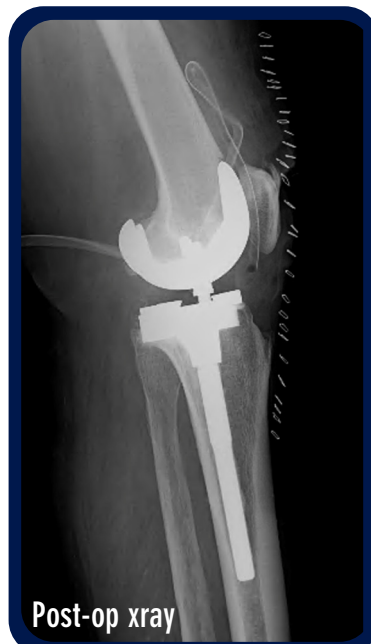

Implant:

- Femur K-MOD sz. 2
- Tibia K-MOD Rev sz.2
- Tibial wedge 10mm on the medial hemiplate
- Tibial stem 10x100mm